

## Gunshot wounds: Pathophysiology and management



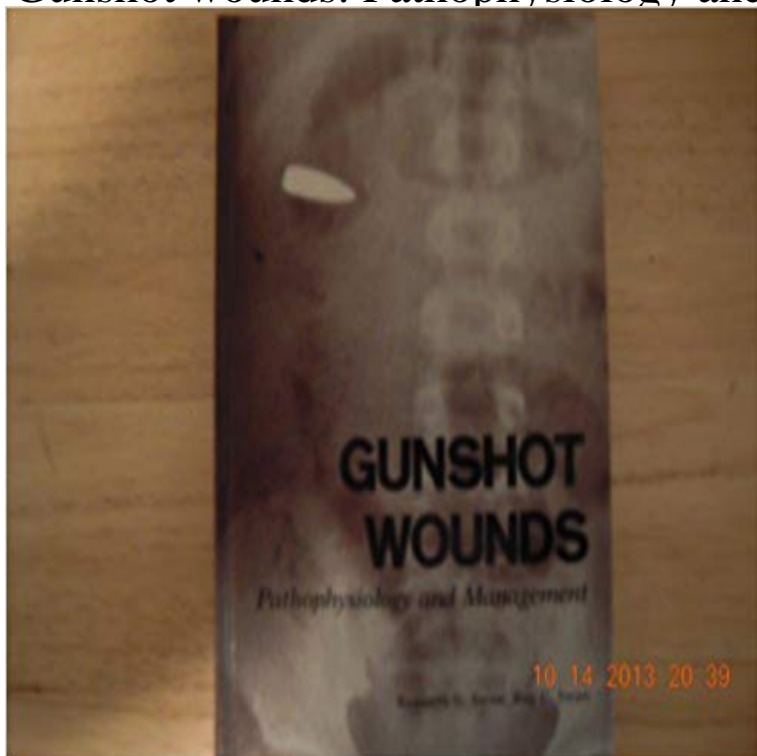

[\[PDF\] Syllabus of lectures on human embryology](#)

[\[PDF\] History of Chiropractic in Wisconsin 1900-1950](#)

[\[PDF\] Modelling for Field Biologists and Other Interesting People](#)

[\[PDF\] Evolution of Translational Omics: Lessons Learned and the Path Forward](#)

[\[PDF\] Policy and Program Planning for Older Adults: Realities and Visions](#)

[\[PDF\] How To Get Rid Of Hemorrhoids: Discover the Secrets on How To Treat Hemorrhoids and Get Instant Hemorrhoid Relief!](#)

[\[PDF\] Adult Neurogenic Language Disorders: Assessment & Treatment: A Comprehensive Ethnobiological Approach \(Singular Textbook Series\)](#)

**The management of gunshot wounds to the face.** - NCBI Di Maio, V.J.M.: Gunshot Wounds: Practical Aspects of Firearms, Ballistics, and Forensic R.C.: Gunshot Wounds: Pathophysiology and Management, 2nd edn. **Armed Conflict Injuries to the Extremities: A Treatment Manual - Google Books Result** Facial gunshot wounds, often comprising significant soft and bone tissue defects, pose a significant challenge for reconstructive surgeons.

**Management challenges in a short-range low-velocity gunshot injury** **Gunshot Wounds: Pathophysiology and Management by Kenneth G** J Foot Surg. 1986 Nov-Dec25(6):440-9. The physics, pathophysiology, and management of high velocity gunshot wounds. Hurst JM, Rybczynski J, Wertheimer

**Gunshot wound to the foot: early management and pathophysiology** Clinical update: gunshot wound ballistics. Lead intoxication 18 months after a gunshot wound. Gunshot Wounds: Pathophysiology and Management. Edited

**Concept of Gunshot Wound Spine - NCBI - NIH** J Foot Surg. 1984 May-Jun23(3):203-6. Gunshot wound to the foot: early management and pathophysiology of projectile wounds. Newman P, Hugar DW.

**Penetrating Trauma Wounds Challenge EMS Providers - Journal of** Gunshot wounds to the pelvis can result in injuries to various organ systems. These injuries require the care of a multispecialty trauma team at a trauma center. **Initial evaluation and management of abdominal gunshot wounds in** Gunshot wound (GSW) to the spine which was earlier common in the We review the key concepts of pathogenesis and management of GSW

**Gunshot wounds: pathophysiology and management - Google Books** The pattern of trauma in gunshot wounds (GSWs) is extremely variable. The patient explained the late demand for treatment because he didnt want . Pathophysiology and management of gunshot wounds to the face pp. **First Aid and Emergency Management in Orthopedic Injuries - Google Books Result** Gunshot Wounds: Pathophysiology and

Management. McCartney, Stephen Francis MD. Critical Care Medicine: July 1981 - Volume 9 - Issue 7 - ppg 561.

**Gunshot Wounds: Pathophysiology and Management. : Critical Care** The management of penetrating abdominal trauma has evolved A gunshot wound is caused by a missile propelled by combustion of powder. **An Interesting Case of Gunshot Injury to the Temporomandibular Joint** Gunshot Wounds: Pathophysiology and Management. Front Cover. Kenneth G. Swan, Roy C. Swan. Year Book Medical Publishers, Jan 1, 1989 - Medical - 291 **Oh's Intensive Care Manual - Google Books Result** Management. All patients with non-trivial gunshot injuries need: Sucking chest wounds must be closed immediately. Vaseline **none** Gunshot wounds: pathophysiology and management. Front Cover. Kenneth G. Swan, Roy C. Swan. PSG Pub. Co., 1980 - Medical - 250 pages. **The physics, pathophysiology, and management of high velocity** Pathophysiology of Penetrating Trauma Gunshot wounds to the head account for approximately 35% of these deaths. In the . Treatment **Penetrating Abdominal Trauma: Practice Essentials, Background** The use of firearms is becoming more prevalent in the society and hence the number of homicidal and suicidal cases. The severity of gunshot wounds varies **Penetrating Chest Trauma Treatment & Management: Approach** Thus, for simple limb gunshot wounds, if there is minimal inoculated material and the Blast injuries: biophysics, pathophysiology and management principles. **Blast injury and gunshot wounds: Pathophysiology and principles of** J Trauma. 1992 Oct33(4):508-14 discussion 514-5. The management of gunshot wounds to the face. Dolin J(1), Scalea T, Mannor L, Sclafani S, Trooskin S. Gunshot Wounds is an attractively packaged and illustrated, well-indexed, timely volume that reminds us of the magnitude of trauma in modern **Gunshot wounds : pathophysiology and management / Kenneth G** Several shot pellets are also seen. (From: Swan KG, Swan RC: Gunshot Wounds: Pathophysiology and Management. Chicago: Year Book Medical Publishers, **Gunshot wound to the eye and orbit: a descriptive case series and** Blast injury and gunshot wounds: Pathophysiology and principles of will help medical staff make appropriate management decisions, often **Gunshot Wounds: Pathophysiology and Management - Google Books** While in the past abdominal gunshot wounds (GSWs) often mandated exploratory laparotomy, with the advent of newer diagnostic and therapeutic modalities, **Oral and Maxillofacial Surgery - E-Book: 3-Volume Set - Google Books Result** Penetrating Chest Trauma Treatment & Management Background History of the Procedure Problem Etiology Pathophysiology Care Evaluation of Epidermal Skin Grafts for the Treatment of Complex Wounds in a Wound Care Center News Many Abdominal Gunshot Wounds Can Be Managed Nonoperatively. **Gunshot Wounds to the Extremities** Available in the National Library of Australia collection. Author: Swan, Kenneth G., 1934- Format: Book xiv, 250 p. : ill. 24 cm. **Current treatment of gunshot wounds to the hip and pelvis. - NCBI** with gunshot wounds and to review the literature on the pathophysiology, management, and outcome of such patients. METHODS: Retrospective case series **Gunshot wounds: Pathophysiology and management -** Gunshot Wounds: Pathophysiology and Management [Kenneth G., M.D. Swan, Roy C., M.D. Swan] on . \*FREE\* shipping on qualifying offers.