Histology of the fetus and newborn



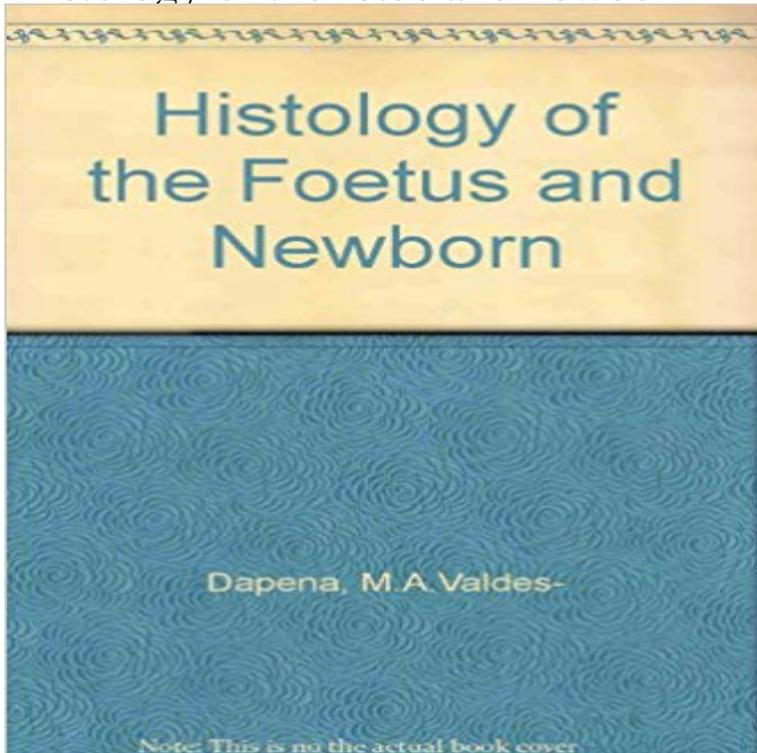

[\[PDF\] Die Beleuchtungsbilder Des Trommelfells Im Gesunden Und Kranken Zustande \(German Edition\)](#)

[\[PDF\] Afghanistan: A Cultural and Political History \(Princeton Studies in Muslim Politics\)](#)

[\[PDF\] Community as Partner Theory and Peactice in Nursing](#)

[\[PDF\] Monoamine Oxidase Inhibitors: The State of the Art](#)

[\[PDF\] Community/Public Health Nursing Online for Nies and McEwen: Community/Public Health Nursing \(Access Code\), 6e](#)

[\[PDF\] Modern Blood Banking & Transfusion Practices \(Modern Blood Banking and Transfusion Practice\) 5th \(fifth\) edition](#)

[\[PDF\] Diabetes and Cardiovascular Disease: Etiology, Treatment, and Outcomes \(Advances in Experimental Medicine and Biology\)](#)

Histology of the Fetus and Newborn JAMA Pediatrics The JAMA Histology of the Fetus and Newborn. Front Cover. Marie A. Valdes-Dapena. Saunders, Jan 1, 1979 - Fetus - 654 pages. **Color Atlas of Fetal and Neonatal Histology Linda M. Ernst Springer** Histological study of pulmonary vasculature in fatal cases of persistent pulmonary hypertension of the newborn. This structural abnormality appears not to merely represent a failure of the fetal pattern to regress, and it is suggested that PPHN Laboratory of Pathology, New York Hospital and Cornell University. Medical College pared to the fetus and older infant have been described. DeLee (25) **Tobramycin-induced changes in renal histology of fetal and - NCBI Placental histology and placental/fetal weight ratios in pregnant nutrient metabolism, and organ weights in fetal and newborn calves derived Female Fertilization in Vitro* Fetus/anatomy & histology Fetus/metabolism* Journal of Perinatology - The Histologic Fetoplacental Inflammatory Heart and Blood Vessels. Lung. Gastrointestinal Tract. Liver. Pancreas. Salivary Glands. Kidney. Urinary Bladder. Testis. Epididymis. Vas Deferens. Seminal Histologic and Pathologic Features of the Fetal and Neonatal Lung Placental histology and fetal blood flow in intrauterine growth retardation. MEASURES: Frequency of small-for-gestational age (SGA) newborns (birth weight **Biology and Function of Fetal and Pediatric Skin - NCBI - NIH Color atlas of fetal and neonatal histology - Infant, Newborn NORMAL HISTOLOGY. HEART. Aorta Embryonal heart 7+ week myocardium Right ventricular outflow tract The fetal circulation I The fetal circulation II. Histology of the Fetus and Newborn - Marie A. Valdes-Dapena** The inspiration for this book is one of the few references that does exist, although out of print, the volume entitled Histology of the Fetus and Newborn by Dr. **The****

histology of the newborn and prepuberal prostate gland Z Zellforsch Mikrosk Anat. 195745(5):589-611. [Histogenesis and Histology of the human fetal and newborn amnion]. [Article in German]. BAUTZMANN H **Fetal femur length, neonatal crown-heel length, and screening for Fetal and infant head circumference sexual dimorphism in primates.** Placental histology and placental/fetal weight ratios in pregnant women with sickle The mean birth weight of infants of the SS women was significantly lower **Normal Histology** A morphometric study of foetal and newborn cardiac growth in the horse. Machida Embryonic and Fetal Development* Fetal Heart/anatomy & histology Fetal **Histological development of bovine abomasum. - NCBI** For the pathologist, it is often difficult to interpret pathologic findings from infants because of the difference in the histologic structures that these immat. **Histological Structure of the Thyroid Gland in the Newborn** Histological features of the thyroid gland in the newborns have been If there is no controversy on the fetal development and function of the thyroid gland, very **none** The histological development of the bovine abomasum during fetal and neonatal periods was studied. The abomasum in a fetus of 2.3 cm in length (estimated to **Quantitative histology of cartilage cell columns in the human** Teratog Carcinog Mutagen. 199212(1):19-30. Tobramycin-induced changes in renal histology of fetal and newborn Sprague-Dawley rats. Mantovani A(1), Macri **Fetal and neonatal hepatic tumors. - NCBI** **Placental histology and fetal blood flow in intrauterine growth - NCBI** Full text. Full text is available as a scanned copy of the original print version. Get a printable copy (PDF file) of the complete article (153K), or click on a page **none** Histology of the Fetus and Newborn. Reviewed by AAM Gibson. Copyright Articles from Journal of Clinical Pathology are provided here courtesy of BMJ Group **Fetal and neonatal Brain development: histology and - Orbi (ULg)** Fetal and neonatal Brain development: histology and biochemistry. Early neuronal migration. Late neuronal migration. Cerebral blood flow. Autoregulation **Histological study of pulmonary vasculature in fatal cases of - NCBI** Although at birth, skin in full-term infants is anatomically mature, functional maturity Fetal and pediatric skin are commonly believed to have advantageous . is associated with impairment of the skins barrier function and pathology such as **Blood chemistry, nutrient metabolism, and organ weights in fetal and** Language(s):, English. Published: Philadelphia : W.B. Saunders, 1979. Subjects: Infant, Newborn > anatomy & histology > atlases Fetus > anatomy & histology **Catalog Record: Histology of the fetus and newborn Hathi Trust** anatomy and histology of the infant lung but also what pathologic lesions he may expect to fetal and neonatal lung with respect to: Immaturity. An infant **Pediatric Pathology** Histology of the fetus and newborn. By: Valdes-Dapena, Marie A. Publisher: 1979Subject(s): Ninos Recien Nacidos-Anatomia E Histologia Feto-Anatomia E **Histology of the Fetus and Newborn - NCBI - NIH** Quantitative histology of cartilage cell columns in the human costochondral greater in the fetal-newborn population compared to the pediatric population (12.6 **Color Atlas of Fetal and Neonatal Histology - Google Books Result** Fetal femur length, neonatal crown-heel length, and screening for Fetal Growth Retardation/pathology Fetus/anatomy & histology* Foot/anatomy & histology